Neurologic Deficit With Use of DuraSeal: A Case Report and Review

Basheer A. Shakir MD John Vender MD Georgia Health Sciences University Department of Neurological Surgery

Clinical History and Presentation

- 49 YO female returns 7 years after a C5-6, 6-7 ACDF for C3-7 posterior decompression and fusion for stenosis and spondylosis.
- Physical exam reveals decreased sensation in her hands bilaterally and left lower extremity.

Pre-operative MRI

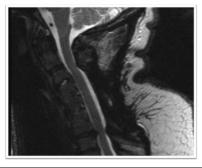

Pre-operative MRI

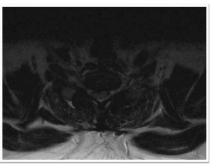

Plan

• C7-T1 ACDF

Intraoperative Course

- Durotomy at level of compression.
- DuraSeal placed upon dural defect, Gelfoam laid on top of sealant.
- · Lumbar drain placed at end of case.
- Otherwise uneventful case, no changes noted in neuro monitoring.

Clinical Course: POD #1

- Patient did well overnight and ambulated well with physical therapy in the AM.
- Became weak (2/5) in left IP late in afternoon.
- Emergent MRI C-spine obtained.

Post-operative MRI

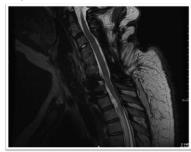

"post-surgical subdural fluid pocket ventral to cord, filled by CSF and probably representing a

Post-operative MRI

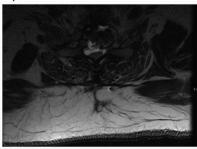

"post-surgical subdural fluid pocket ventral to cord, filled by CSF and probably representing a subdural hygroma"

Clinical Course: POD #1

- Upon return from MRI, lumbar drain disconnect noted without flow from proximal catheter.
- Lumbar drain catheter reconnected and flushed with drainage reestablished.
- Neurological exam improved in LLE to 4/5 strength in IP, but RLE "ticklish" to touch.

Clinical Course: POD #1

- Overnight lumbar drain with minimal output, requiring multiple flushes.
- LD replaced, passed easily to 20 cm with guide wire, but without CSF drainage, 5 cc flushed in and 5 cc returned.
- Again weak in left IP, now 3/5 in quadriceps.
 Patient reports needing to "see leg to move it."
- RLE strength, distal LLE strength and sensation preserved.

Clinical Course: POD #2

 CT Myelogram performed in AM through existing catheter, seen at T5-6 level.

CT Myelogram

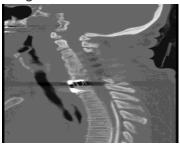

Tapered appearance of subarachnoid space at T2-3 indicated thecal sac compression and myelographic block

Clinical Course: POD #3

- T2-3 subarachnoid shunt
 - Transpedicular approach performed for hygromapleural shunting
- Post operatively 4/5 RLE, 2/5 LLE initially, then 5/5 strength throughout except LLE (0/5)

Post-shunt MRI

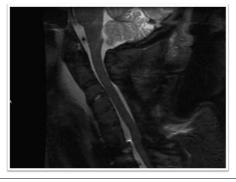

Clinical Course

- Underwent rehab, returned to clinic with RLE numbness with good strength, LLE 2/5.
- · Readmitted 2 months later for RLE weakness.

Post-shunt

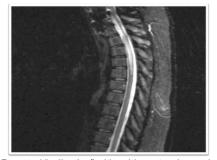

R ventral "collection" with subjacent syrinx and hvdromvelia

Clinical Course

- T1 transpedicular approach for fenestration of cyst, CSF emerged under pressure, no gelatinous material.
- Subtle improvement in SSEP's noted.
- Overall no improvement in neurologic status, minimal decrease in size of collection on MRI.

Final procedure

- Reoperative cervical laminectomies, T1-5 laminectomies, bilateral facetectomies, T5 with bilateral foraminotomies.
- C3-T5 fusion, C7 T1 osteotomies, revision of cyst-pleural shunt.
- Amorphous proteinacious material seen on histology (brownish material ventral to cord from reopening of dura at T2-3).

Post-decompression

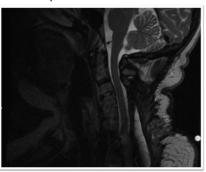

Post-decompression

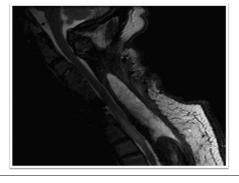

Post-decompression

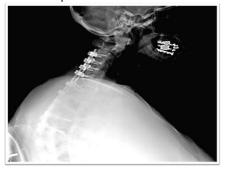

Clinical Course

- Back to rehab.
- · Ultimately walking.

Complications of DuraSeal

- Entrapped hematoma after cervical laminectomies and application for durotomy.
- Expansion after C5-6 ACDF with quadraparesis.
- Migration after application for durotomy for lumbar discectomy, causing radiculopathy and later cauda equina, proximal to site of durotomy.
- · May increase risk for aseptic meningitis.

Radiographic Appearance

- High water content, so can mimic pseudomeningocele, inflammatory collection.
- Differentiated with contrasted CT scan and MRI using inversion recovery.
- · Occasionally difficult with CT scan with contrast.

Durotomy

- · Inadvertent durotomy 14%.
- Expensive.
- Associated with arachnoiditis, meningitis, epidural abscess.
- DuraSeal (polyethylene glycol hydrogel) useful adjunct for watertight closure in one study.
- Has been shown to be safe, also shown to reduce radiculitis.

Alternative

- Tisseel and other fibrin glues superior in one study, with less extent and severity of adhesions.
- No advantage to repair of duodenal perforation in rats using DuraSeal or fibrin glue in another study.
- DuraSeal Exact (shows promise in decreasing scar tissue formation after lumbar microdiscectomy).

Fibrin glues vs. Sealants

- Review of literature shows Tisseel enjoying wide off-label use.
- DuraSeal associated with two cases of paralysis.
- BioGlue described as "neurotoxic" even by manufacturer.
- EVICEL appeared in only two animal studies.
- DuraSeal Exact

Sources Cited

- Kim KD, Wright NM. Polyethylene glycol hydrogel spinal sealant (DuraSeal Spinal Sealant) as an adjunct to sutured dural repair in the spine: results of a prospective, multicenter, randomized controlled study. Spine (Phila Pa 1976). 2011 Nov 1;36(23):1906-12. PubMed PMID: 22008746.
- Neuman BJ, Radcliff K, Rihn J. Cauda equina syndrome after a TLIF resulting from postoperative expansion of a hydrogel dural sealant. Clin Orthop Relat Res. 2012 Jun;470(6):1640-5.
 PubMed PMID: 21952743; PubMed Central PMCID: PMC3348307.
- Parker SR, Harris P, Cummings TJ, George T, Fuchs H, Grant G. Complications following decompression of Chiari malformation Type I in children: dural graft or sealant? J Neurosurg Pediatr. 2011 Aug;8(2):177-83. PubMed PMID: 21806360.

Sources Cited

- Hutchinson RW, Mendenhall V, Abutin RM, Muench T, Hart J. Evaluation of fibrin sealants for central nervous system sealing in the mongrel dog durotomy model. Neurosurgery. 2011 Oct;69(4):921-8; discussion 929. PubMed PMID: 21552173.
- Karagöz Avci S, Yüceyar S, Aytaç E, Bayraktar O, Erenler I, Ustün H, Uzun H, Ertürk S. Comparison of classical surgery and sutureless repair with DuraSeal or fibrin glue for duodenal perforation in rats. Ulus Travma Acil Cerrahi Derg. 2011 Jan;17(1):9-13. PubMed PMID: 21341127.
- Lee G, Lee CK, Bynevelt M. DuraSeal-hematoma: concealed hematoma causing spinal cord compression. Spine (Phila Pa 1976). 2010 Dec 1;35(25):E1522-4. PubMed PMID: 21102284.

Sources Cited

- Epstein NE. Dural repair with four spinal sealants: focused review of the manufacturers' inserts and the current literature.
 Spine J. 2010 Dec;10(12):1065-8. Review. PubMed PMID: 21094467.
- Kus LH, Rotenberg BW, Duggal N. Use of tissue glues in endoscopic pituitary surgery: a cost comparison. Can J Neurol Sci. 2010 Sep;37(5):650-5. PubMed PMID: 21059513.
- Fransen P. Reduction of postoperative pain after lumbar microdiscectomy with DuraSeal Xact Adhesion Barrier and Sealant System. Spine J. 2010 Sep;10(9):751-61. Epub 2010 Jun 12. PubMed PMID: 20542472.

Sources Cited

- Thavarajah D, De Lacy P, Hussain R, Redfern RM. Postoperative cervical cord compression induced by hydrogel (DuraSeal): a possible complication. Spine (Phila Pa 1976). 2010 Jan 1;35(1):E25-6. PubMed PMIP: 2004/2044
- Weinstein JS, Liu KC, Delashaw JB Jr, Burchiel KJ, van Loveren HR, Vale FL, Agazzi S, Greenberg MS, Smith DA, Tew J Jr. The safety and effectiveness of a dural sealant system for use with nonautologous duraplasty materials. J Neurosurg. 2010 Feb;112(2):428-33. PubMed PMID: 19645538.
- Rihn JA, Patel R, Makda J, Hong J, Anderson DG, Vaccaro AR, Hilibrand AS, Albert TJ. Complications associated with singlelevel transforaminal lumbar interbody fusion. Spine J. 2009 Aug;9(8):623-9. Epub 2009 May 30. PubMed PMID: 19482519.

Sources Cited

- Mulder M, Crosier J, Dunn R. Cauda equina compression by hydrogel dural sealant after a laminotomy and discectomy: case report. Spine (Phila Pa 1976). 2009 Feb 15;34(4):E144-8. PubMed PMID: 19214084.
- Kacher DF, Frerichs K, Pettit J, Campbell PK, Meunch T, Norbash AM. DuraSeal magnetic resonance and computed tomography imaging: evaluation in a canine craniotomy model. Neurosurgery. 2006 Feb;58(1 Suppl):ONS140-7; discussion ONS140-7. PubMed PMID: 16543872.
- Than KD, Wang AC, Etame AB, La Marca F, Park P.
 Postoperative management of incidental durotomy in minimally invasive lumbar spinal surgery. Minim Invasive Neurosurg. 2008 Oct;51(5):263-6. Epub 2008 Oct 14. PubMed PMID: 18855289.